EXHIBIT D

3/14/12 Head CT Findings – Showing Brain Dead

3/14/12 Head CT Findings



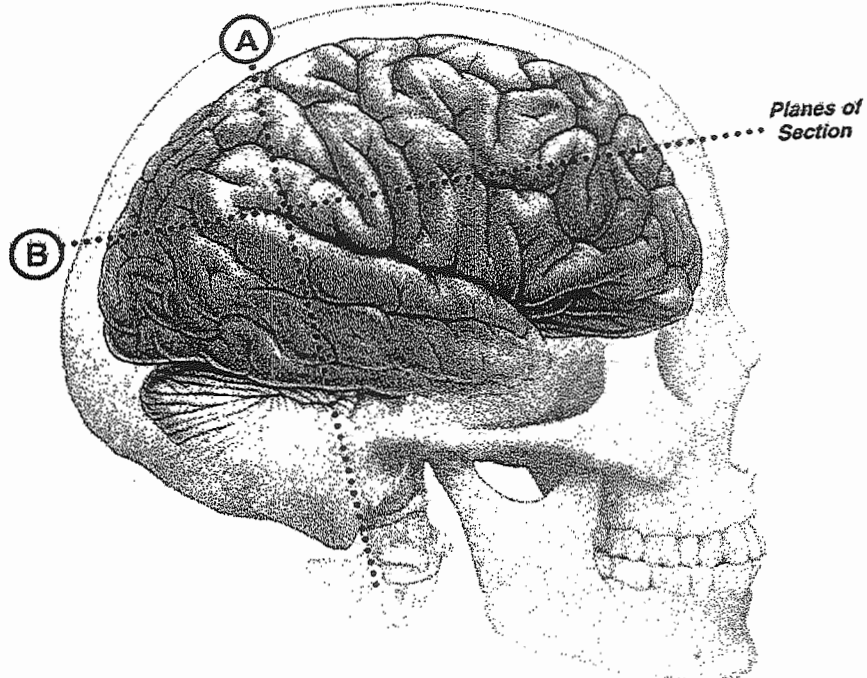

Axial View of Head



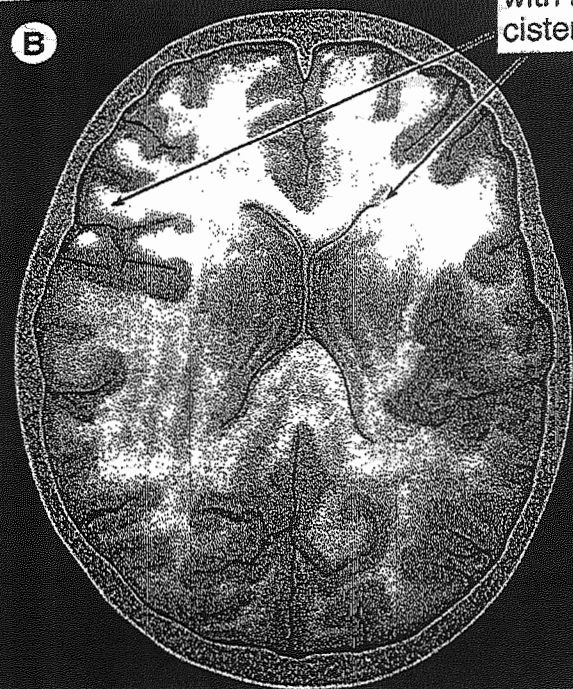

Severe intracranial edematous changes with near complete effacement of sulci, cisterns and the ventricular system

Findings consistent with brain death

3/14/12 Axial CT
Im: 20/34



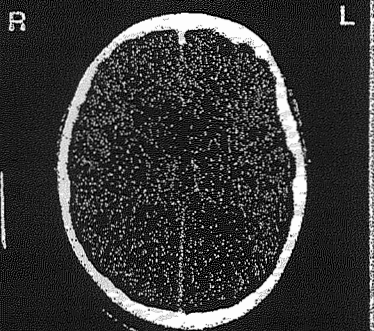

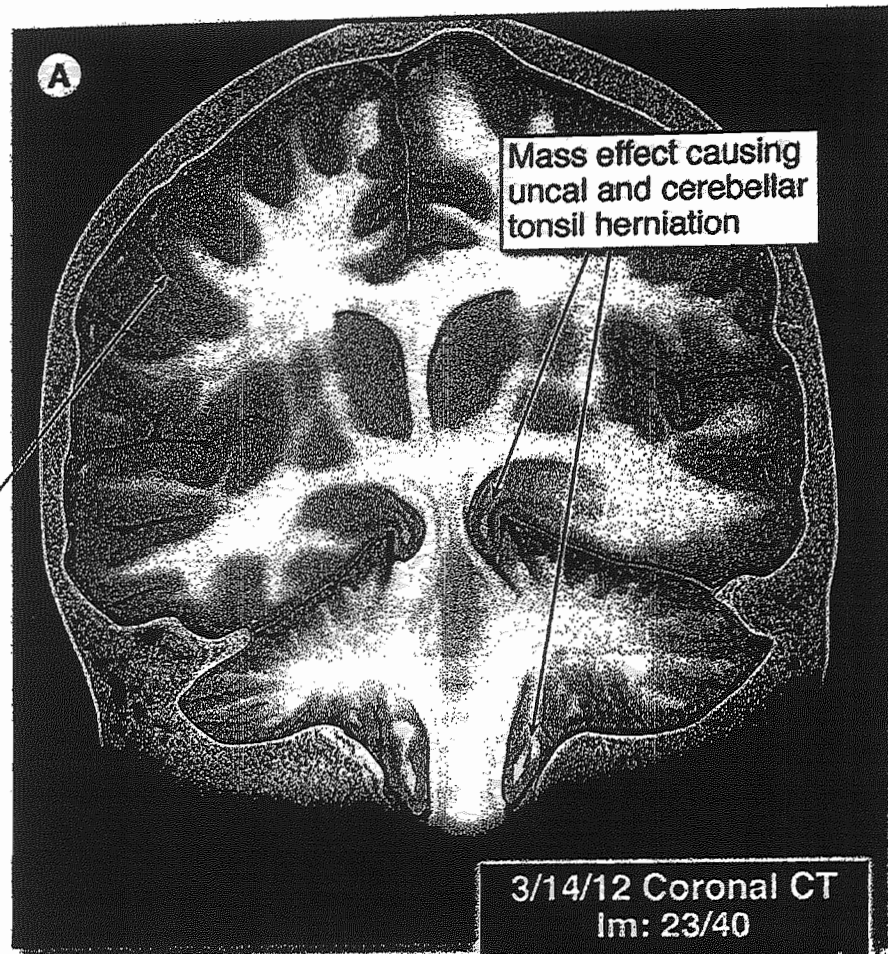

Mass effect causing uncal and cerebellar tonsil herniation

Coronal View of Head

3/14/12 Coronal CT
Im: 23/40

